# Task Force Report

# Guidelines for the interpretation of the neonatal electrocardiogram

A Task Force of the European Society of Cardiology

# P. J. Schwartz<sup>1</sup> (Chair), A. Garson, Jr<sup>2</sup>, T. Paul<sup>3</sup>, M. Stramba-Badiale<sup>4</sup>, V. L. Vetter<sup>5</sup>, E. Villain<sup>6</sup> and C. Wren<sup>7</sup>

<sup>1</sup>Department of Cardiology, University of Pavia and IRCCS Policlinico S. Matteo, Pavia, Italy; <sup>2</sup>University of Virginia, Charlottesville, VA, U.S.A.; <sup>3</sup>The Children's Heart Program of South Carolina, Medical University of South Carolina, Charleston, SC, U.S.A.; <sup>4</sup>Pediatric Arrhythmias Center, IRCCS Istituto Auxologico Italiano, Milan, Italy; <sup>5</sup>Division of Pediatric Cardiology, Department of Pediatrics, Children's Hospital of Philadelphia, University of Pennsylvania School of Medicine, Philadelphia, PA, U.S.A.; <sup>6</sup>Division of Pediatric Cardiology, Department of Pediatrics, Hôpital Necker Enfants Malades, Paris, France; <sup>7</sup>Department of Paediatric Cardiology, Freeman Hospital, Newcastle upon Tyne, U.K.

Introduction	1329
Normal electrocardiogram in the newborn	
Normal values	
Technology	
Artefacts	
Electrocardiographic measurements	
Heart rate	
P wave	
QRS complex	
QT interval	
ST segment and T wave	
Abnormal electrocardiogram in the newborn	
Heart rate	
Sinus arrhythmia	1333
Sinus tachycardia	
Sinus bradycardia	
Other bradycardias	
P wave	1335
Atrioventricular conduction	1335
Complete (3rd) atrioventricular block	1335
1st and 2nd atrioventricular block	1336
Intraventricular conduction	1336
Bundle branch block	1336
Non-specific intraventricular conduction	
abnormalities	1336
Wolff-Parkinson-White syndrome	1336
QRS axis and amplitude	1338
Right ventricular hypertrophy	1338

*Correspondence:* Peter J. Schwartz, MD, FESC, FACC,, FAHA, Professor & Chairman, Department of Cardiology, Policlinico S. Matteo IRCCS, Viale Golgi, 19-27100 Pavia, Italy.

Left ventricular hypertrophy	1338
Low QRS voltage	
Ventricular repolarization	1338
QT prolongation: differential diagnosis	1339
Long QT syndrome	1339
ST segment elevation	1341
Atrial and ventricular arrhythmias	1341
Atrial/junctional	1341
Premature atrial beats	1341
Supraventricular tachycardia	1342
Atrial flutter	1342
Ventricular arrhythmias	1342
Premature ventricular beats	1342
Ventricular tachycardia	1343
Accelerated ventricular rhythm	1343
Conclusion	
Acknowledgements	1343
References	1343

# Introduction

Most cardiologists who care for adults have no or minimal experience with electrocardiograms (ECGs) recorded in infants. So far, this has had no practical implications because only seldom are they requested to examine a neonatal ECG. This situation, however, may change as some European countries have begun to consider the possibility of introducing in their National Health Services the performance of an ECG during the first month of life in all newborns, as part of a cardiovascular screening programme.

The background of this evolution is multiple, but it lies largely in the realization that early identification of life-threatening arrhythmogenic disorders, which often manifest in infancy, childhood or even later, may allow initiation of effective preventive therapy. A large prospective study has indicated that some infants with prolonged QT interval in the first week of life had sudden death, and would have previously been labelled as victims of the Sudden Infant Death Syndrome<sup>[1]</sup>. Furthermore, in infants with this diagnosis, post-mortem molecular screening may reveal the presence of the long OT syndrome  $(LOTS)^{[2]}$ . As with most screening tests, a single ECG must be put into context (e.g. family history, etc.). Additionally, it is traditional to examine neonatal ECGs looking for those with parameters below the 2nd or exceeding the 98th percentile. While it is true that these values are 'abnormal' in a strict statistical sense, very often 'abnormality' does not imply the presence of a disease, or of a risk for clinically relevant events. This depends largely on the parameter under examination. However, also the reverse may be true and, in the neonate, a completely normal ECG may be seen with multiple types of congenital heart defects and with the entire spectrum of arrhythmias. This call for caution does not detract from the valid concept that the identification of ECG abnormalities in the newborn can be the first step toward a meaningful act of preventive medicine.

Should this neonatal screening indeed be introduced as part of National Health Services, then hospital cardiologists - most of whom are unfamiliar with neonatal ECGs - would be asked to read these tracings. The European Society of Cardiology (ESC) has realized the potential implications for European cardiologists and for health care, and has acted accordingly. Through the Committee for Practice Guidelines and Policy Conferences, chaired by Werner Klein, it has instituted this Task Force. The experts were designated by the Guidelines Committee and approved by the Board of the ESC. The panel was composed of physicians and scientists involved in clinical practice in University and non-University hospitals. Members were selected to represent experts of different European countries; in addition, two non-European members were included for their worldwide recognized expertise in the field of pediatric electrocardiography.

The ESC considers medical education and the improvement of clinical practice among its major obligations. The main objective of the present report is to present adult cardiologists with a consensus document designed to provide guidelines for the interpretation of the neonatal ECG, focusing on the most clinically relevant abnormalities and on the ensuing management and referral options. This document aims also at providing paediatricians and neonatologists with updated information of clinical relevance that can be detected from a neonatal ECG. The procedure used for developing and issuing these guidelines was in accordance with the recently issued 'Recommendations for Task Force creation and report writing', (http://www.escardio.org/scinfo/guidelines\_ recommendations.htm) which is a position document of the ESC Committee for Practice Guidelines and Policy Conferences.

This document was reviewed and approved by the Commitee for Practice Guidelines and Policy Conferences. It was endorsed by the Board of the ESC and represents the official position of the ESC with regard to this subject. These guidelines will be reviewed two years after publication and considered as current unless the 'Guidelines' Committee revises or withdraws them from circulation.

This Task Force was financed by the budget of the Committee for Practice Guidelines and Policy Conferences of the ESC and was independent of any commercial, health or governmental authorities.

# Normal electrocardiogram in the newborn

#### Normal values

Changes occur in the normal ECG from birth to adult life. They relate to developmental changes in physiology, body size, the position and size of the heart relative to the body, and variations in the size and position of the cardiac chambers relative to each other. The major changes in the paediatric ECG occur in the first year of life with the majority of normal adult values being abnormal in the newborn. Likewise, many normal newborn values and patterns would be abnormal in the adult. Normal electrocardiographic values in the paediatric population traditionally derive from those published in 1979 by Davignon et al.<sup>[3]</sup>. From the ECGs of 1027 infants less than 1 year of age and among these, 668 in the first month of life, the percentile distribution of electrocardiographic variables was calculated. It is important to refer to tables of normal values as shown in Table 1. A recent large study by Rijnbeek et al.<sup>[4]</sup> included an extremely low number of neonates (n=44) but no one below 3 weeks of age. Thus, the percentile tables published by Davignon are recommended for use in clinical practice. Other references on the reading of ECGs in neonates and children are available<sup>[5,6]</sup>.

#### Technology

The normal newborn ECG should include 12 leads. Other leads,  $V_{3R}$ ,  $V_{4R}$  and  $V_7$ , may provide additional information to evaluate possible congenital heart lesions.

The current use of computerized digital ECG systems affects newborn ECGs to a greater extent than those of older children or adults<sup>[7]</sup>. The newborn ECG may have

Age group	Heart rate (beats . min <sup>- 1</sup> )	Frontal plane QRS axis <sup>a</sup> (degrees)	P wave amplitude (mm)	P-R interval <sup>a</sup> (s)	$\begin{array}{c} QRS \\ duration^a \\ V_5 \end{array}$	Q III° (mm)	QV <sub>6</sub> <sup>c</sup> (mm)	RV <sub>1</sub> <sup>b</sup> (mm)	SV <sup>1b</sup> (mm)	R/S V <sub>1</sub> <sup>c</sup>	RV <sub>6</sub> <sup>b</sup> (mm)	SV <sub>6</sub> <sup>b</sup> (mm)	R/S V <sub>6</sub> °	SV <sub>1</sub> +RV <sub>6</sub> <sup>c</sup> (mm)	R+SV <sub>4</sub> <sup>c</sup> (mm)
0–1 days 1–3 days 3–7 days 7–30 days 1–3 months	93–154 (123) 91–159 (123) 90–166 (129) 107–182 (149) 121–179 (150)	$\begin{array}{c} +59 \ \text{to} \ +192 \ (135) \\ +64 \ \text{to} \ +197 \ (134) \\ +77 \ \text{to} \ +187 \ (132) \\ +65 \ \text{to} \ +187 \ (132) \\ +61 \ \text{to} \ +114 \ (75) \\ +31 \ \text{to} \ +114 \ (75) \end{array}$	9.9.8 9.9.8 9.9 9.9 9.8 9.8 9.8 9.8 9.	$\begin{array}{c} 0.08-0.16 \ (0.11) \\ 0.08-0.14 \ (0.11) \\ 0.08-0.14 \ (0.10) \\ 0.07-0.14 \ (0.10) \\ 0.07-0.13 \ (0.10) \end{array}$	$\begin{array}{c} 0.02-0.08 & (0.05) \\ 0.02-0.07 & (0.05) \\ 0.02-0.07 & (0.05) \\ 0.02-0.08 & (0.05) \\ 0.02-0.08 & (0.05) \\ 0.02-0.08 & (0.05) \end{array}$	5 5 4 5 5 5 5 4 5 5 5 5 6	1:7 2:8 2:8 2:8 2:7	5-26 5-27 3-24 3-21·5 3-18·5	$\begin{array}{c} 0-22\cdot 5\\ 0-21\\ 0-17\\ 0-11\\ 0-11\\ 0-12\cdot 5\end{array}$	9.8 7.7 4.7 4.7	$\begin{array}{c} 0-11\\ 0-12\\ 0.5-12\\ 2.5-16\\ 5-21\\ 5-21\end{array}$	$\begin{array}{c} 0-9.8\\ 0-9.5\\ 0-9.8\\ 0-9.8\\ 0-9.8\\ 0-7.2 \end{array}$	10 11 12 12	29 22 23 28 29 27 29 88	52 52 48 53 53
From ref. [3]. <sup>a</sup> 2nd–98th per <sup>b</sup> 2nd–98th per °98th percentil	From ref. [3]. "2nd–98th percentile (mean) "2nd–98th percentile (1 mm = $100 \mu V$ ) "98th percentile (1 mm = $100 \mu V$ )	100 μV) V)													

 Table 1
 Normal neonatal ECG standards\*

Eur Heart J, Vol. 23, issue 17, September 2002

a higher voltage and shorter duration QRS complexes resulting in a higher percentage of high frequency components. The recommendations of a number of groups vary as to the best bandwidth cutoffs and sampling frequency to reduce error<sup>[8,9]</sup>. Higher bandwidth cutoffs may alter amplitude of signals by as much as 46%<sup>[10]</sup>. This would make standards determined from analogue signals or digitized signals at lower sampling rates and lower frequency cutoffs different from those at higher settings. The current American Heart Association recommendation for paediatric ECGs is 150 Hz as a minimum bandwidth cutoff and 500 Hz as a minimum sampling rate<sup>[11]</sup>. The Rijnbeek study reported normals using a higher sampling rate of 1200 Hz. Compared to Davignon's study, which used a sampling rate of 333 Hz, the newborn upper limits in Rijnbeek's study were 12–25% higher than in Davignon's<sup>[3,4]</sup>.

# Artefacts

Artefacts are common in newborn ECGs and include limb lead reversal and incorrect chest lead positioning. In addition, electrical interference, usually 60 cycles, can occur in hospital settings from bedside monitors, warmers or other equipment.

Other artefacts occur because of various types of patient movement common in neonates. These artefacts may be random as with hiccoughs or limb movement. Normal complexes are seen along with the artefacts, and the intrinsic rhythm of the patient is not affected. Other common artefacts include a fine, often irregular undulation of the baseline from muscle tremors or jitteriness. Again, the intrinsic rhythm is not affected. The size of the QRS complex and the baseline may wander in a cyclic fashion with respirations. It should be noted that the neonate breathes from 30–60 times per min.

The main clue in determining the presence of an artefact is to evaluate whether it affects the intrinsic rhythm and if it is timed such that it could be a true depolarization. A signal within 80 ms from a true QRS complex could not occur from an electrophysiologic point of view.

#### Electrocardiographic measurements

Because of the current limitations of electronic measurements in newborn ECGs, intervals should be hand measured as the computerized systems are often inaccurate in the newborn. Intervals in children increase with increasing age, reaching most of the adult normal values by 7–8 years of age.

# Heart rate

Heart rate can be determined by a variety of methods. It should be noted that normal neonates may have rates

between 150–230 beats  $\dots$  min<sup>-1</sup>, especially if they are crying or agitated. Over 200 beats  $\dots$  min<sup>-1</sup>, one-half small box can make an appreciable difference in heart rates.

Heart rates between the 2nd and 98th percentile in the first year of life are shown in Table 1. The normal heart rate increases from the first day of life, it reaches a peak between the first and the second month and then declines returning to the values recorded at birth by the sixth month. During the following 6 months, it remains rather stable and then slowly declines after 1 year due to maturation of vagal innervation of the sinus node<sup>[12]</sup>. Clinically significant gender differences in heart rate are not seen in the neonatal period.

# P wave

The P wave axis is a vector indicating the direction of activation, which is away from the site of origin. By identifying the quadrant location of the P wave axis one can determine the site of origin of the rhythm. For example, sinus rhythm originates in the high right atrium transcribing a P wave with an axis in the quadrant bordered by 0 and  $\pm 90^{\circ}$ . Measurements are available for P wave amplitude (Table 1). The P wave is generally pointed in lead II and aVF and more rounded in other leads. Lead V<sub>1</sub> may be diphasic.

The PR interval is measured from the onset of the P wave to the Q or R wave if no Q wave is present. The PR interval, measured in lead II, increases with age and decreases with heart rate. The normal neonatal PR interval ranges from a minimum of 70 ms to a maximum of 140 ms, with a mean of 100 ms.

# QRS complex

The normal full-term neonate has an axis between 55° and 200° but by 1 month, the normal upper limit has fallen to 160° or less. Although one might identify an axis of 120° as right axis deviation in an adult, it is a normal finding in a newborn. The QRS axis in the premature newborn ECG ranges between 65° and 174°.

The duration of the QRS complex is measured from the beginning to the end of the ventricular depolarization complex and it should be measured in a lead with an initial Q wave<sup>[5]</sup>. QRS duration in the newborn and infant is narrow (<80 ms). Normal QRS duration increases with age. Normal values for QRS complex duration in lead V<sub>5</sub> are displayed in Table 1.

QRS morphology in the newborn may have more notches and direction changes than seen in older children or adults. The direction of the Q wave in the precordial or horizontal plane indicates the direction of septal depolarization. Normally, there is a Q wave in leads  $V_5-V_6$  indicating depolarization from left to right. Normal values of Q wave amplitudes vary with the lead and with age. Q wave amplitudes may be as high as 0.55 mV in lead III or 0.33 mV in aVF at 1 month. Q wave duration >30 ms is abnormal. The appearance of secondary r waves (r' or R') in the right chest leads is frequent in normal neonates.

Davignon *et al.*<sup>[3]</sup> provided 'normal' values in infants. The use of 2nd and 98th percentiles to define normality implies that 4% of the population are 'abnormal' for any given single measurement, so 'normal' ranges have to be interpreted with caution (Table 1). Thomaidis *et al.* published normal voltages from healthy term and premature neonates<sup>[13]</sup>.

# QT interval

The QT interval is the interval between the beginning of the QRS complex and the end of the T wave. The QT measurement should be made in leads II,  $V_5$ , and  $V_6$ with the longest value being used. The main difficulty lies in identifying correctly the point where the descending limb of the T wave intersects the isoelectric line. Due to the fast heart rate of infants the P wave may be superimposed on the T wave, particularly when the QT interval is prolonged. In this case, the end of the T wave should be extrapolated by drawing a tangent to the downslope of the T wave and considering its intersection with the isoelectric line.

The QT interval duration changes with rate and it is usually corrected (QTc) by using Bazett's formula. Correction of the QT interval requires a stable sinus rhythm without sudden changes in the RR interval. QTc is equal to QT interval in seconds divided by the square root of the preceding RR interval in seconds. To avoid timeconsuming calculations, a simple chart (Fig. 1) where the value of QTc is easily obtained by matching QT and RR interval in millimetres (given the paper speed at  $25 \text{ mm} \cdot \text{s}^{-1}$ ) has been produced. When heart rate is particularly slow or fast the Bazett's formula may not be accurate in the correction but it remains the standard for clinical use.

The mean QTc on the 4th day of life is  $400 \pm 20 \text{ ms}^{[1]}$ and, at variance with the adult, no gender differences are present<sup>[14]</sup>. Therefore, the upper normal limit of QTc (2 standard deviations above the mean, corresponding to the 97.5 percentile) is 440 ms. By definition, 2.5% of normal newborns are expected to have a QTc greater than 440 ms. In healthy infants there is a physiological prolongation of QTc by the second month (mean 410 ms) followed by a progressive decline<sup>[15]</sup>, so that by the sixth month QTc returns to the values recorded in the first week.

*Pitfalls with QT measurement.* Despite its apparent simplicity the measurement of the QT interval is fraught with errors. The simple fact that a small square on the ECG paper is equivalent to 40 ms explains why healthy scepticism should accompany claims of clinical importance attached to very small degrees of 'QT prolongation'. An attempt should be made to measure with

10 ms (1/4 of a mm) while we recognize that this may be within measurement error.

# ST segment and T wave

ST segment elevations >1 mm above the isoelectric line are uncommon in the newborn. In neonates and infants it is better to consider as the isoelectric line the TP segment instead of the PQ segment. T waves are normally quite variable in the first week of life. After 1 week, the T wave is negative in lead V<sub>1</sub> and positive in V<sub>5</sub>-V<sub>6</sub>.

# Abnormal electrocardiogram in the newborn

#### Heart rate

#### Sinus arrhythmia

Since sinus arrhythmia is less pronounced at fast heart rate, neonates show a more regular rhythm than young children and adolescents, particularly in the first week of life. Sinus arrhythmia should be differentiated from wandering pacemaker, which manifests itself with a gradual change of P wave axis and morphology and that is due to a shift of the pacemaker from the sinus node to the atrium and the atrioventricular (AV) junction. Although wandering pacemaker may accompany other types of bradyarrhythmia, it has no pathologic meaning. *Work-up* 

No work-up should be necessary unless significant bradycardia coexists.

#### Sinus tachycardia

Sinus tachycardia is a sinus rhythm with a heart rate above the normal limit for age. In the newborn the upper normal limit (98th percentile) is 166 beats .  $min^{-1}$  in the first week and 179 beats .  $min^{-1}$  in the first month. After the sixth month the upper normal limit declines to approximately 160 beats .  $min^{-1}$  and at 1 year is 151 beats .  $min^{-1}$ . These values have been measured from ECGs recorded when infants were awake and quiet. It has to be noted that newborn infants may transiently reach a heart rate up to 230 beats .  $min^{-1}$ .

*Causes.* Sinus tachycardia may be a sign of any condition associated with an increase of cardiac output. The most frequent causes of sinus tachycardia in the neonatal period are represented by fever, infection, anaemia, pain, and dehydration (hypovolaemia). Other causes of sinus tachycardia include neonatal hyperthyroidism and myocarditis, particularly when it is not proportionate to the level of fever. Myocarditis is usually, but not necessarily, associated with other clinical signs, such as gallop rhythm, or ECG abnormalities, including T wave changes and conduction disturbances.

+	_	ш	6.00	6.25	6.50	6.75	7.00	7.25	7.50	7.75	0.00 35 8	8.50			in 9.52			10.00	202	10.75	8	.25	20	13 00	12.25	12.50	.75	13.00		Ē					
_		T Desm								310 7.							390	400 10	420 10.50	430 10		450 11	460 11	4/0 11 100 13		00 12	510 12		msec	5					-
_		18.50 740 m				-	_	_	-	360	-	-	_	_	-	-	-	465	-	-	-	-	_	540 55a	-	-	-	_	740 m	8.50			-		-
		18.25 1	-			-			_	363	_	_			_	_	_	468	-	-	_	_	-	220	_	_		-		18.25			_		-
		720 1	-			318			-	-	280	-	-	_	_	-	460	-	-	-	-	-	-	566 400	-	-		613		1 00.81					1
		17.75 1	-			320		-	-	-	200	-	-	-	-	-	463	-	-	-	-	-	-	228	-	-	-	617		1 (1/./1					1
		17.50 1	-			323			359	_	202	_			_	_	466	_	-	-	_	_	_	200	_	-			200						-
-		17.25 1 690	_			_			_	373	_	-			-	_	-	482	-	-	_	_	_	200 270	_	-		_		1 42.7			_		1
		17.00 1 680			315	-			-	376	-	-			-	-	473	-	-	-	-	-	-	-	594	-		_	_	00./1		_			1
		16.75 1 670			318	330	342	354	367	379	103	-	428		-	-	-	489	513	525	-	-	562	5/4	200	-	623	_		6./5					
		16.50 660	-		320	332	345	357	369	382	106	419	431	443	455	468	480	492	517	529	542	554	566	5019	603	615	628	640	660	16.50					
		16.25 650	3		322	335	347	360	372	385	1004	422	434	447	459	471	484	496	201	533	546	558	571	202	608	620	633	_		16.25					
		16.00 640	2		325	338	350	363	375	888	400	425	438	450	463	475	488	200	525	538	550	563	575	800	613	625	638	650	640	16.00					
		15.75 630	8	315	328	340	353	365	378	391	402	428	441	454	466	479	491	504	529	542	554	567	580	292	617	630	643	655	630	15./5					
		15.50	ŝ	318	330	343	356	368	381	394	400	432	445	457	470	483	495	508	533	546	559	572	584	59/	622	635	648	660	620	15.50					
		15.25 610		320	333	346	359	371	384	397	410	435	448	461	474	487	499	512	538	551	563	576	589	615 615	627	640	653			15.25					
		15.00 600		323	336	349	361	374	387	400	614 A06	439	452	465	478	491	503	516	542	555	568	581	594	620	633	645	658	671	600						
		14.75 590	8	325	338	352	365	378	391	404 1	4120	443	456	469	482	495	208	521	547	560	573	586	599	67E	638	651	664	_		14./5					
		14.50 580	315	328	341	355	368	381	394	401	450	446	460	473	486	499	512	525	551	565	578	591	604	10	643	657	670	683	580						
		14.25	318	331	344	358	371	384	397	-	-	450	464		_	203	-	230	229	570	583	-	-	626	-	-	-	_		14.25					
		560	+	33	-	361	-	-	-	414	-	-	-	-	-	-	-	535	-	-	-	-	-	871	655	-		-		14.00					
	<u>8</u>	13.75	-	337	-	364			-	_	401	-	-		_	-	526	_	-	-	-	-	-	-	699	_		-		13./5	sva				
	R-R interval	5 13.50	+-	_					_	422	_	-			_	_	_	544	222	585	_	_	_	640 653	_	-		_		13.50	R-R interval				
	2	0 13.25 530	-	-	-	-		-	-	426	-	-			508	-	536	-	-	-	-	_	-	040 850	_	-		_		0 13.25	ż				
		5 13.00	-	-	-	-	-	-	-	-	444	-	485	-	_	-	-	555	-	-	-	-	-	200	-	-	707			5 13.00					
		0 12.75	-	-	-	378	-		-	434	-	-			_	-	-	260	-	-	-	-	-	-	-	00 20			510						
		5 12.50	╋	-	-	382			-	438	-	-			_	_	-	566	_	-	-	_	-	-	693	\$			500						
		0 12.25	-	-	_	386		-	-	_	14	-			_	-	_	7 571	-	-	_	_	-	1/9 5	ŝ				0 490	210					
	_	75 12.00 0 480	-	-	-	4 390	-	-	-	-	402	-	-	_	-	4 548	-	-	-	-	-	-	1 664	õ	_	_				12.00					
		50 11.75	-	-		8 394			_	_	7 40/	_			_	0 554	_			_	-	3 656	67	_	_					G/.11.00			_		
		25 11.50 0 460		369				2 428													6 649	99						_	0 460	22 LL					
		00 11.25	35	7 37	238	7 40	2 41	7 43	4 :	146	4 6	2 9 3 - 2	8 52	353	8 55	3	8	9 9 9 9	0 6 0 6					_	_			_	440 450	0					
							7 42	442 437	145	3 46	0 0 0	2 12 2 12	14 52	9 54	55	9 57	28	0 20	5 G	648		_	_	-	+	-		_	430 44	/11 9/					
		10.50 10.75 420 430	_	381				447 44															-	-	+			_	64	50 10			_		
		10.25 10. 410 45	_		-				_	484 4	_	_	547 54		_	593 56	_	_	5									_	10 420	25 10			_		
		10.00 10. 400 41		395 36				459 45	_	_	_				_	_	_	.8	-					-	-	-		-	400 410	00			nula		
		9.75 10. 390 40	_	400 35	-			464 45						-	592 58	-	6	-	+			_	-	-	+	-		-	390 40	/5 10		_	torn		
			_	406 40	_	_		470 46								ö	_	_	-			_	_	_	-							_	zetť's		
$\vdash$	_	10	+-	-		_			_	_	_	_			ĕ	+		+	-	-			-	+	-	-		-	370 380	25 G			; Ba.	$\left  \right $	-
+	-	9.00 9.25 360 370	-	_				483 47								+	+	+	+	-			+	+	+	-			360 37			-	m.s <sup>-</sup>	$\left  \right $	
$\vdash$	-	8.75 9.00 350 360	_	_				490 46								+	+	+	+	+			+	+	+	-		_	350 36	-6 -6 -6		-	25 m	+	
+	-	8.50 8. 340 35						497 45								+	+	+	+	-			+	+	+			-	340 35	20		-	ed: ;	+	
$\vdash$		msec 34	_	-				290 46		310 55		340	350	60	2	<u>@</u>	390	400	000	8	6	450	8	4/0	36	500	10	520	msec 34	20		-	* Paper speed: 25 mm.s "; Bazett's formula	+	
$\vdash$	_	um m	6.00 24		50 2(	6.75 27	00 2	7.25 29	20	75 3	0 00 00 00 00 00 00 00 00 00 00 00 00 0	0 2 2 2 2 2 3	8.75 35	9.00 36	9.25 37	9.50 38	9.75 39	10.00 40	1 20 4	10.75 430	11.00 4/	.25 4.	11.50 46	11./5 4	12.25 49	50 50	12.75 5	13.00 52		E		-	Pape		
		1E	ø	0	9	ø	7.		r r	~ ¢	oα	n w	α	တ်	ர்	ത്	တံု	÷l÷	-19 -	19	∓	÷	;= :	= \$	-16	÷l₽	12	2		-			*		

Finally, several drugs that are commonly used during infancy, e.g. beta adrenergic agonists or theophyllin, may induce sinus tachycardia. In the newborn, these may have been transmitted across the placenta or through breast milk.

#### Work-up

The evaluation of these patients should be performed according to the underlying condition. If myocarditis is suspected an echocardiogram should be performed. Appropriate acute treatment of causes of tachycardia may be considered. Persistence of elevated rates should be further evaluated.

#### Sinus bradycardia

Sinus bradycardia is defined as a sinus rhythm with a heart rate below the normal limit. In the neonatal period the lower normal limit (2nd percentile) is 91 beats  $. \min^{-1}$  during the first week and 107 beats  $. \min^{-1}$  in the first month of life. At the first month the lower limit increases to 121 beats  $. \min^{-1}$  and declines to approximately 100 beats  $. \min^{-1}$  in the following months. At 1 year the lower normal limit is 89 beats  $. \min^{-1}$ . These values apply to an ECG recorded in the awake state when heart rate is measured over two respiratory cycles.

*Causes.* Central nervous system abnormalities, hypothermia, hypopituarism, increased intracranial pressure, meningitis, drugs passed from the mother to infant, obstructive jaundice, and typhoid fever represent causes of sinus bradycardia. As a consequence when sinus bradycardia is present on the surface ECG such conditions should be excluded. Hypothyroidism is another cause of bradycardia and is often associated with the so-called 'mosque sign', a dome-shaped symmetric T wave in the absence of a ST segment. Transient sinus bradycardia has been observed in newborns from anti-Ro/SSA positive mothers, especially women with lupus erythematosus or other connective diseases.

A lower than normal heart rate has been described in patients affected by LQTS, a phenomenon which is evident in the neonatal period<sup>[16]</sup>. It may sometimes represent the first sign of the disease during the foetal period<sup>[17]</sup>.

#### Work-up

24-h Holter monitoring may be helpful for further evaluation when a heart rate below 80-90 beats . min<sup>-1</sup> is present on surface ECG during infancy. Evaluation for underlying conditions should be performed.

#### Other bradycardias

Sinus pauses in newborns may last from 800 to 1000 ms. Pauses >2 s are abnormal. Sinus pauses may be followed by escape beats which arise from the atria or from the AV-junction. It has to be noted that even healthy neonates may show periods of junctional rhythm, i.e. a sequence of narrow QRS complexes in the absence of preceding P waves.

*Causes.* Infants with autonomic nervous system dysfunction consisting of augmented vagal tone may have sinus bradycardia, or significant sinus pauses of several seconds. These generally occur during feeding, sleep, defecation, or other times of increased vagal tone.

Apparent life-threatening events (ALTE), described as loss of consciousness accompanied by pallor and hypotonia, have been related to vagal overactivity which may manifest as sinus pauses or abrupt bradycardia. ALTE may be associated with apneic episodes, or gastroesophageal reflux, that may precede severe bradycardia.

Infants with LQTS not only tend to have sinus bradycardia but may also have sinus pauses. *Work-up* 

24-h Holter monitoring may be useful for the assessment of significant bradycardia. Long pauses secondary to excessive vagal tone may be eliminated by the use of atropine, and rarely require pacemakers. Treatment of other underlying diseases should be undertaken.

#### P wave

Abnormal P waves may be seen in infants with atrial enlargement or non-sinus origin of the P wave. Ectopic atrial rhythms originate most commonly from the low right atrium (0 to  $-90^{\circ}$ ), high left atrium (+90 to +180°) or the low left atrium (+180 to +270°).

Right atrial enlargement and/or hypertrophy typically produces increased P wave amplitude with a normal P wave duration. The P wave axis usually remains normal so the effect is usually best seen in lead II.

Left atrial enlargement and/or hypertrophy typically produces an increased and prolonged negative terminal deflection of the P wave in lead V<sub>1</sub> (generally accepted as >40 ms in duration and 0·1 mV in amplitude). Left atrial enlargement also causes exaggerated notching of the P wave in lead II although this is not a specific sign. *Work-up* 

An echocardiogram should be performed when clinically indicated.

#### Atrioventricular conduction

During atrial tachycardia, it is possible to observe 1/1 conduction through the atrio-ventricular node at rates over 300 beats . min<sup>-1</sup>.

#### Complete (third degree) atrioventricular block

Complete AV block implies complete absence of conduction from atrium to ventricle. ECG shows normal atrial activation and slower dissociated regular QRS complexes. Congenital complete block is observed in complex congenital heart malformations<sup>[18]</sup>.

Approximately one out of every 15 000 to 20 000 live births results in a baby with isolated AV block. The association between isolated neonatal AV block and maternal connective tissue disease is well established and ascribed to the presence of anti Ro/SSA and La-SSB antibodies in the mothers. Nearly every mother with an affected child has circulating antibodies. However, only 2 to 5% of women with known antibodies will have a first child with AV block<sup>[19]</sup>. Mortality rate in patients with neonatal AV block is still high, especially during the first 3 months of life<sup>[20]</sup>. Acquired complete AV block is rare in neonates. It is mainly infective (viral myocarditis, HIV infection) or may be related to tumours.

#### First and second degree atrioventricular block

Neonates may present with first or second degree AV block and rare reports exist demonstrating progression to complete AV block after birth in children with and without antibody mediated conduction disorders<sup>[21]</sup>.

Long QT syndrome is occasionally complicated by impaired atrioventricular conduction, mostly 2:1 AV block<sup>[22,23]</sup>. Functional AV block can be observed in neonates because they have a fast atrial rate and the P wave falls within the very prolonged T wave. Cases of infra-Hisian block location at the His-Purkinje level have been demonstrated<sup>[24,25]</sup>. In spite of different treatment modes including the use of high doses of betablockers and pacing, there is still significant mortality.

Heart block associated with prolonged QT interval has been described in neonates and infants receiving cisapride. Second degree AV block due to QT interval prolongation has been also reported with the use of other agents such as diphemanil<sup>[26]</sup> or doxapram in premature infants.

#### Work-up

In neonates and infants with AV conduction abnormalities clinical history of autoimmune disease and plasma titres of maternal antibodies (anti Ro/SSA and antiLa/ SSB) should be performed. When neonates have abnormal AV nodal conduction without maternal antibodies, an ECG should also be performed on the parents and siblings (see intraventricular abnormalities). Neonates with first degree AV block should be followed with additional ECGs in the following months. Neonates and infants with second or third degree AV block need a complete paediatric cardiologic work-up, including an echocardiogram. The only effective treatment of congenital complete AV block in neonates with symptoms or a low ventricular escape rhythm is permanent artificial pacing.

#### Intraventricular conduction

#### Bundle branch block

Congenital isolated complete right (RBBB) and left bundle branch block are very rare in neonates. Southall *et al.* found only one case of complete RBBB in a population of 3383 apparently healthy newborn infants<sup>[27]</sup>. The classical ECG in Ebstein's anomaly of the tricuspid valve displays a prolonged PR interval and a wide RBBB. Left anterior fascicular block is found in association with congenital heart malformations such as atrio-ventricular canal defects and tricuspid atresia. In severe cardiomyopathy, interruption of the left bundle, which results from the involvement of the left ventricle and/or its conduction system, has been reported and carries a poor prognosis<sup>[28]</sup>. Hereditary bundle branch block is an autosomal dominant genetic disease that was mapped in some families to the long arm of chromosome 19<sup>[29,30]</sup>. Affected individuals have various combinations of conduction defects such as RBBB, left or right QRS axis deviation or AV block; the r' pattern may as well be the prelude to a conduction block. Abnormalities have been described in patients as young as 15 days.

#### Non-specific intraventricular conduction abnormalities

Non-specific intraventricular conduction abnormalities are very rare in neonates and infants with normal heart structures<sup>[31]</sup>. They may be a manifestation of inflammation in myocarditis or endocarditis.

#### Work-up

Neonates and infants with intraventricular conduction abnormalities need a complete paediatric cardiologic work-up. Evaluation of possible underlying causes should be performed. An ECG should also be performed on the parents and siblings.

#### Wolff–Parkinson–White syndrome

The anatomical substrate of preexcitation in Wolff– Parkinson–White (WPW) syndrome is a direct muscular connection between the atria and ventricles. Since accessory pathways rarely show decremental conduction, the electrical impulse is conducted prematurely to the ventricles resulting in a short PR interval. Conduction through the atrioventricular node and the accessory pathway results in collision of two electrical wavefronts at the ventricular level causing a delta wave and a fusion QRS complex with prolonged duration.

The diagnosis of preexcitation is solely based on the findings of the surface ECG (Fig. 2). Intermittent preexcitation is not uncommon in newborns and infants. Depending on the location of the accessory pathway as well as the conduction properties of the atrioventricular node, even continuous preexcitation may be subtle and only detected in the mid-precordial leads. A study in newborns indicated a high prevalence of WPW syndrome when two of the four following characteristics were noted: PR interval ≤100 ms, QRS complex duration  $\geq 80$  ms, lack of a Q wave in V<sub>6</sub> and left axis deviation<sup>[32]</sup>. Short PR intervals are also observed in mannosidosis. Fabry's disease, and Pompe's disease<sup>[5]</sup>. A common cause of a short PR interval in a normal heart is a low right atrial pacemaker. In this instance, the P wave is negative in lead aVF and positive or isoelectric in lead I. The intraatrial conduction time from the high to low right atrium is eliminated and therefore the PR interval may be up to 40 ms less than normal.

The prevalence of WPW syndrome in the paediatric population has been estimated at 0.15 to  $0.3\%^{[33]}$  with an incidence of newly diagnosed cases of approximately four per 100 000 persons per year for all age groups<sup>[34]</sup>. Numbers, however, vary greatly depending upon symptoms, age, gender and the intracardiac anatomy of the population studied<sup>[35,36]</sup>. In children with structural heart disease, the prevalence has been estimated at 0.33 to  $0.5\%^{[37]}$ . Ebstein's anomaly of the tricuspid valve,

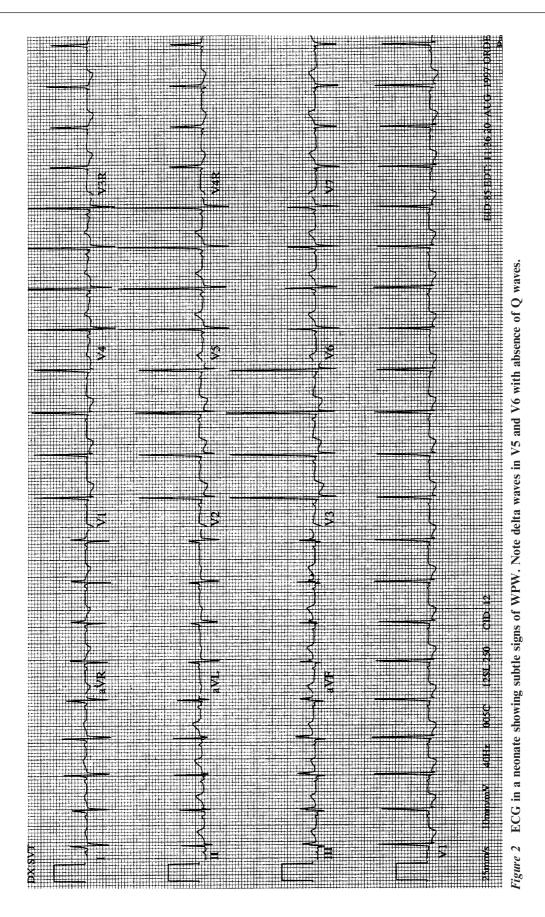

Eur Heart J, Vol. 23, issue 17, September 2002

l-transposition of the great arteries, hypertrophic cardiomyopathy and cardiac tumours are associated with an increased prevalence of preexcitation<sup>[36,37]</sup>.

*Clinical counterparts.* In WPW syndrome the typical form of paroxysmal supraventricular tachycardia (orthodromic) results from reentry antegradely through the atrioventricular node and retrogradely through the accessory pathway. As digoxin shortens the antegrade effective refractory period of the accessory pathway and promotes rapid atrioventricular conduction during atrial flutter or atrial fibrillation over the pathway, the use of digoxin is contraindicated at any age <sup>[38,39]</sup>. Verapamil should also be avoided as it may increase the ventricular response rate during atrial fibrillation in those patients, and may cause cardiovascular collapse in infants and young children.

The incidence of sudden death in preexcitation syndrome during childhood has been estimated to be as high as  $0.5\%^{[34]}$  and cardiac arrest may be the initial presentation in children with preexcitation<sup>[35]</sup>. However, data on newborns and infants are lacking. One study on a series of 90 newborns and infants with WPW syndrome and supraventricular tachycardia reported sudden death in two patients with a normal heart during follow-up. Both infants, however, had been treated with digoxin<sup>[36]</sup>.

Finally, there are no sufficient data on newborns and infants with an incidental finding of preexcitation on ECG concerning the occurrence of paroxysmal supraventricular tachycardia later on during their life. *Work-up* 

Congenital heart disease is more common in infants and young children with preexcitation, with a prevalence as high as 45% for infants with an ECG pattern consistent with a right-sided accessory pathway<sup>[36]</sup>. Thus, in every young patient with a preexcitation pattern on surface ECG, a complete 2-dimensional echocardiographic work-up is recommended to rule out any intracardiac abnormality.

Assessment of the conduction properties of the accessory pathway, i.e. the antegrade effective refractory period and the shortest RR-interval with preexcitation, by transesophageal programmed stimulation may be useful in selected patients for risk stratification and mode of therapy.

# QRS axis and amplitude

Abnormal axis implies a mean frontal plane QRS vector outside the normal range and must take into account the relative right axis deviation seen in normal neonates. Left axis deviation is seen in a variety of abnormalities including atrioventricular septal defect, ventricular septal defect, tricuspid atresia, and WPW syndrome, but may be occasionally observed in otherwise normal infants.

#### *Right ventricular hypertrophy*

Right ventricular hypertrophy may be suspected from a QR complex in  $V_1$ , an upright T wave in  $V_1$  (normal in

the first week of life), increased R wave amplitude in  $V_1$ , and increased S wave amplitude in  $V_6$  (according to the Davignon criteria). Sensitivity and specificity has not been tested in the neonate. QR patterns are commonly seen with pressure overload congenital lesions, rSR' patterns are seen in volume overload lesions.

#### Left ventricular hypertrophy

The performance of the ECG in recognition of left ventricular hypertrophy is poorer than generally recognized and, again, has not been specifically tested in neonates. Left ventricular hypertrophy is expected to produce increased left sided voltages. Garson<sup>[5]</sup> described the most helpful ECG signs in children as being T wave abnormalities in leads V<sub>5</sub> and V<sub>6</sub>, increased R wave amplitude in  $V_6$ , increased S wave amplitude in  $V_1$ (according to the Davignon criteria), and a combination of these last two variables. Left to right shunt lesions may result in left ventricular hypertrophy, but this may be in association with right ventricular hypertrophy and manifested as biventricular hypertrophy. Left ventricular hypertrophy in the newborn may be attenuated by the normal right-sided predominance of the newborn. The normal premature heart may not have developed the right-sided predominance, especially if <28 weeks gestation, and left ventricular predominance may be present.

#### Low QRS voltage

In the limb leads the total amplitude of R+S in each lead  $\leq 0.5 \text{ mV}$  may be indicative of myocarditis or cardiomyopathy. Work-up

Evaluation of the underlying causes should be performed. An echocardiogram should be performed when clinically indicated.

#### Ventricular repolarization

There is a simple reason that makes clinically important the analysis of ventricular repolarization abnormalities: their presence could be the harbinger of a significant risk for life-threatening arrhythmia. It is established that newborns found to have a prolonged QTc (>440 ms) on the fourth day of life have an increased risk for sudden death<sup>[1]</sup>. Some of these sudden deaths have previously been labelled as Sudden Infant Death Syndrome.

On the other hand, the presence of confounding factors — above all the ambiguities in their quantification — calls for caution before making hasty diagnoses associated with need for therapy and with considerable parental anxiety.

Ventricular repolarization can be evaluated on the surface ECG by measuring the QT interval duration and by analysing the morphology of the ST segment and of the T wave. Measurements of the QT interval should be performed by hand.

It is important to remember that QT duration may change over time. Accordingly, it is recommended

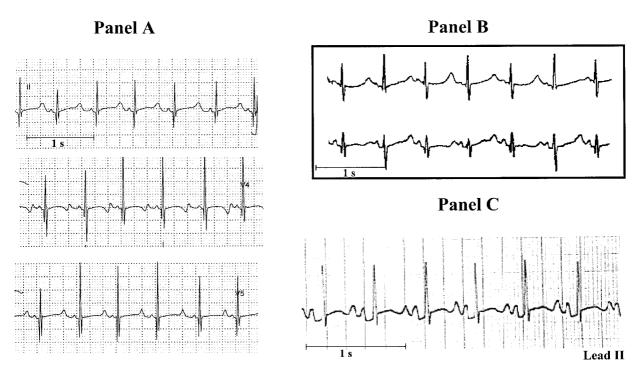

Figure 3 ECG tracings of three newborns with LQTS diagnosed in the first months of life. Mutations on the potassium channel gene KvLQT1 (panel A) and on the sodium channel gene SCN5A (panel B) were identified. Panel B modified from ref. [44].

repeating the ECG in those infants found to have a prolonged QTc on the first ECG. While exceptions do exist, the more prolonged the QTc interval, the greater the likelihood of its clinical significance. A QTc close to 500 ms implies a clear abnormality even taking into account potential measurement errors.

#### QT interval prolongation: differential diagnosis

Electrolyte disturbances are fairly common and may cause QT prolongation. Among them, hypocalcaemia (less than  $7.5 \text{ mg} \cdot \text{dl}^{-1}$ ) usually produces a distinctive lengthening of the ST segment. Hypokalaemia and hypomagnesaemia, often encountered in infants who have had vomiting or diarrhoea, usually decrease T wave amplitude and increase U wave amplitude. Central nervous system abnormalities can produce QT prolongation and T wave inversion.

Several drugs commonly used in the neonatal period and during infancy may induce QT interval prolongation; among them are macrolide antibiotics such as spyramycin<sup>[40]</sup>, erythromycin, clarithromycin and also trimethoprim. Prokinetics such as cisapride have been positively linked to QT interval prolongation. All these drugs share one action: they block  $I_{Kr}$ , one of the ionic currents involved in the control of ventricular repolarization.

Neonates born from mothers with autoimmune diseases and positive for the anti-Ro/SSA antibodies may also show QT interval prolongation, sometimes with QTc values exceeding 500 ms<sup>[41]</sup>, which tends to be transient and to disappear by the sixth month of life, concomitantly with the disappearance of the anti Ro/SSA antibodies.

Finally, some of the neonates with QT interval prolongation may be affected by the congenital LQTS. This possibility has to be carefully evaluated because of its implications for management.

#### Long QT syndrome

Long QT syndrome, whose prevalence appears to be close to 1/3000-1/5000, is characterized by the occurrence of syncopal episodes due to torsades de pointes ventricular tachycardia (VT) and by a high risk for sudden cardiac death among untreated patients<sup>[42]</sup>. Importantly, in 12% of patients with LOTS, sudden death was the first manifestation of the disease and in 4% this happened in the first year of life<sup>[42]</sup>. This point alone mandates the treatment of all those diagnosed as affected, even if there are no symptoms. Long QT syndrome is a genetic disease due to mutations of several genes all encoding ionic (potassium or sodium) currents involved in the control of ventricular repolarization. In most cases, several members of the same family are gene-carriers. Low penetrance exists in LQTS, which means that gene-carriers may not show the clinical phenotype and may have a normal QT interval<sup>[43]</sup>. Therefore a normal OT in the parents does not rule out familial LQTS. In addition, approximately 30% of cases are due to 'de novo' mutations which imply unaffected parents and no family history. 'De novo'

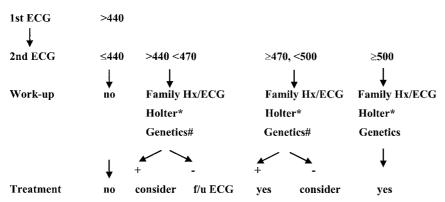

Figure 4 QT prolongation management flow chart. Electrolytes, echocardiogram, intracranial ultrasound are recommended in the appropriate clinical situation. In cases of positive genetics and QTc >440 ms, therapy is indicated. #In cases of a positive family history (Hx) for LQTS; \*See text.

LQTS mutations have been demonstrated in infant victims of cardiac arrest and sudden death diagnosed as Sudden Infant Death Syndrome<sup>[2,44,45]</sup>. Even though relatively few LQTS patients have cardiac events during the first year of life, the vast majority become symptomatic later on, either during childhood or adolescence according to genetic subgroups<sup>[46]</sup>. Therefore treatment must continue. Beta-blockers are the first choice therapy in LQTS and are effective in preventing recurrences in 80% of already symptomatic patients; different degrees of protection exist according to genetic subgroups<sup>[46]</sup>. If beta-blockers are unable to prevent new cardiac events, additional drug therapy, left cardiac sympathetic denervation, pacemakers or the implantable cardioverter defibrillator should be considered based on evidence, with due consideration for body size.

ECG tracings of newborns with LQTS are shown in Fig. 3.

Work-up

It is well understood that the likelihood of having LQTS increases with increasing QTc; however, since a small percentage of LQTS patients has a QTc <440 ms<sup>[47]</sup>, the correlation between QT prolongation and the presence of the syndrome is not absolute. Therefore, the following discussion is presented as guidelines based upon experience and current knowledge, and is likely to be updated frequently. Given the life-threatening potential of the disease, once the diagnosis of LQTS becomes probable, it is recommended that these infants are referred to a specialist as soon as possible.

• First ECG: QTc above 440 ms, the upper limit of normal.

Exclude other causes of acquired QT interval prolongation and obtain a detailed family history for the possibility of familial LQTS. Episodes of early sudden death, fainting spells, and seizures-epilepsy should alert to this possibility. The ECG should be repeated after a few days to confirm the abnormal finding. Subsequent management depends on (1) presence or absence of family history suggestive for LQTS, and (2) the degree of QT interval prolongation. The presence of complex ventricular arrhythmias would have additional importance. The following stepwise approach involves infants with and without a family history for LQTS (Fig. 4). If family history is positive, then — as LQTS is an autosomal dominant disease — the infant has a 50% probability of being affected and complete diagnostic procedures should be performed, as always with LQTS families.

• The second ECG is normal.

If the first QTc was <470 ms, dismiss the case. If the first QTc was  $\geq 470$  ms, then plan a third ECG after 1–2 months to remain on the safe side.

• The second ECG shows a QTc between 440 and 470 ms. In these cases with persistent borderline QT prolongation, electrolytes, including calcium and magnesium, should be checked. Clinical history of autoimmune disease and plasma titres of maternal antibodies (anti Ro/SSA and antiLa) should be performed. T wave morphology may be helpful; for example, the presence of notches on the T wave in the precordial leads further suggests the presence of LQTS<sup>[48]</sup>. Additionally, mild bradycardia can also be found in LQTS. ECGs should be obtained from the parents and siblings of the neonate.

In the absence of family history of LQTS, symptoms or arrhythmias, a 24-h Holter monitoring should be obtained to look for T wave alternans, complex ventricular arrhythmias or marked QTc prolongation, and the ECG should be periodically checked during the first year. No treatment is currently recommended. With a positive family history, the probability of LQTS becomes high. Additional diagnostic procedures (24-h Holter monitoring, echocardiogram and genetic screening) should be performed and initiation of therapy could be considered.

• The second ECG shows a  $QTc \ge 470$  and <500 ms.

All diagnostic procedures listed above should be performed and a third ECG should be planned within a month. In case of a positive family history, therapy should be initiated. Even without a family history, therapy should be considered.

Even in infants with a very prolonged QTc in the first month of life, the ECG may normalize. If subsequent

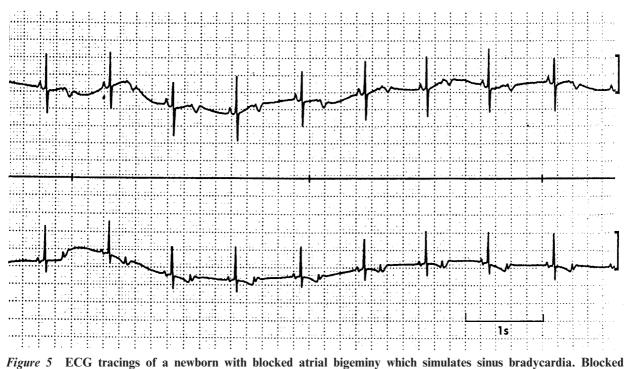

P waves are present when examining the T waves.

ECGs and diagnostic procedures do not confirm the presence of LQTS, it is logical to progressively withdraw therapy and to return to periodic observations.

• The second ECG shows a  $QTc \ge 500 \text{ ms.}$ 

Infants with a  $QTc \ge 500$  ms are very likely to be affected by LQTS and to become symptomatic. All diagnostic procedures listed above should be performed and these infants should be treated.

Highest risk. The presence of QTc close to 600 ms, or of T wave alternans, or of 2:1 AV block secondary to major QT prolongation, or of hearing loss, identify infants at extremely high risk<sup>[47,49]</sup>.

#### ST segment elevation

*Causes.* There are multiple causes of ST segment elevation in infancy. The most frequent is pericarditis. Less frequent causes of ST segment elevation with or without T wave abnormalities are hyperkalaemia, intracranial haemorrhage, pneumothorax and pneumopericardium, subepicardial injury due to anomalous left coronary artery or to Kawasaki disease with cardiac involvement. Whenever an anomalous left coronary artery or, more frequently, Kawasaki disease produce an acute myocardial infarction, QT prolongation may also be present.

ST segment elevation with a RBBB pattern in the right precordial leads  $(V_1-V_2)$  is the typical finding of the Brugada syndrome, a genetic disorder associated with a high incidence of sudden cardiac death secondary to ventricular fibrillation, in the absence of cardiac structural abnormalities<sup>[50]</sup>. The ST segment elevation is typically downsloping or 'coved' and it is followed by a negative T wave, at variance with the early repolariz-

ation syndrome where ST segment elevation has an upward concavity, it is confined to mid-precordial leads and is associated with a positive T wave. The diagnosis of the Brugada syndrome is made difficult by the intermittent nature of the ECG abnormalities, as 40% of cases may normalize transiently. Rare cases of Brugada syndrome have been reported during infancy<sup>[51,52]</sup>. *Work-up* 

Whenever the underlying cause has been identified, it should be treated. If the Brugada syndrome is suspected, careful family history should be collected, 24-h Holter monitoring obtained, and the patient should be referred to a specialist.

# Atrial and ventricular arrhythmias

#### Atrial/junctional

*Premature atrial beats.* A premature atrial beat is a premature P wave. Premature atrial beats usually have a different morphology and mean vector from sinus P waves. In regular sinus rhythm at a normal rate, a P wave that occurs before the next expected P wave is a premature atrial beat. A premature atrial beat may be conducted to the ventricles normally, or with ventricular aberration or not conducted or 'blocked'. Occasionally, blocked premature atrial beats occur in a bigeminal sequence, so-called 'blocked atrial bigeminy'. This rhythm simulates sinus bradycardia; it is important to examine the T waves carefully for blocked P waves (Fig. 5). In infants, since the refractory periods of the bundle branches are similar, premature atrial beats may be conducted with either RBBB or left bundle branch

	Sinus tachycardia	SVT	Atrial flutter	VT
History	Sepsis, fever, hypovolaemia, etc.	Usually otherwise normal	Most have a normal heart	Many with abnormal heart
Rate	Almost always <230 b/min	Most often 260–300 b/ min	Atrial 300–500 b/min. Vent. 1:1 to 4:1 conduction	200–500 b/min
R-R interval variation	Over several seconds may get faster and slower	After first 10–20 beats, extremely regular	May have variable block (1:1, 2:1, 3:1) giving different ventricular rates	Slight variation over several beats
P wave axis	Same as sinus almost always visible P waves	60% visible P waves, P waves <i>do not</i> look like sinus P waves	Flutter waves (best seen in LII, LIII, aVF, V <sub>1</sub> )	May have sinus P waves continuing unrelated to VT (AV dissociation), retrograde P waves, or no visible P waves
QRS	Almost always same as slower sinus rhythm	After first 10–20 beats, almost always same as sinus	Usually same as sinus, may have occasional beats different from sinus	Different from sinus (not necessarily 'wide')

Table 2 Distinguishing tachyarrhythmias in infants

SVT=Supraventricular tachycardia.

VT=ventricular tachycardia.

aberration. It is relatively common in the same strip to see premature atrial beats conducted normally, aberrantly and blocked. It is relatively uncommon for an infant to have both premature atrial beats and premature ventricular beats, although it does occur. Therefore, in an infant with premature P waves and wide QRS complexes on the same strip, a careful search should be made for a premature P wave preceding a wide QRS, before making the diagnosis of both premature atrial beats and premature ventricular beats on the same strip.

#### Work-up

In patients with frequent premature atrial beats, a follow-up ECG at 1 month may be performed. Relatively long periods of blocked atrial bigeminy may simulate sinus bradycardia. The distinction is important since blocked atrial bigeminy is most often benign while severe sinus bradycardia may accompany systemic illness.

Supraventricular tachycardia. Supraventricular tachycardia (SVT) is a rapid regular tachyarrhythmia, which results from an abnormal mechanism originating proximal to the bifurcation of the bundle of His and does not have the morphology of atrial flutter. This definition of SVT specifically excludes sinus tachycardia (Table 2) and premature wide QRS. The usual infant with SVT has an extremely regular R-R interval after the first 10-20 beats, most often at rates greater than 230 beats . min  $^{-1}$  and usually 260–300 per min. In 60% of cases, the P waves are visible, but the P waves almost always have a different morphology from sinus. In over 90% of infants and children with SVT, the QRS complex is narrow and in only 3% is the QRS complex different from the underlying sinus QRS. Therefore, the persistent aberration of SVT in infants is exceedingly rare, implying that in the majority of infants with a QRS complex different from sinus, the diagnosis is VT. In very rare

cases of SVT in infants, there may be atrial tachycardia with AV block or junctional tachycardia with AV dissociation.

Work-up

It is important to document SVT with a 12-lead ECG before attempting conversion of the rhythm unless the infant is critically ill. After sinus rhythm is achieved, the WPW pattern should be sought on a 12-lead ECG. Treatment to prevent further episodes of SVT in infancy is generally recommended. An echocardiogram is indicated to determine ventricular function or the presence of congenital heart disease.

Atrial flutter. Atrial flutter is characterized by a rapid, regular form of atrial depolarization: the 'flutter wave'. The picket fence morphology is similar to adults. However, the flutter wave durations are generally 0.09 to 0.18 s with atrial rates in infants between 300–500 beats . min<sup>-1</sup>. In general, there is variable AV conduction from 1:1 to 4:1 yielding an irregular ventricular rate. The QRS complex is usually the same as in sinus rhythm although there may be occasional aberrancy (Table 2). Due to the occasional association with WPW, this pattern should be specifically sought.

Other types of supraventricular arrhythmias such as atrial fibrillation or multifocal tachycardia are extremely rare in the neonate.

#### Work-up

Conversion to sinus rhythm should be attempted. An echocardiogram is worthwhile to determine ventricular function and the possible presence of congenital heart disease.

#### Ventricular arrhythmias

*Premature ventricular beats.* A premature ventricular beat is manifest on the surface ECG as a premature abnormal QRS (not similar to the sinus QRS complex) that is not preceded by a premature P wave. It is

important to recognize that in infants, the QRS duration may be normal — or slightly prolonged (i.e. less than 0.08 s) — but if the complex has a different morphology from the sinus, and is not preceded by a premature P wave, the diagnosis is a premature ventricular beat. The relationship between morphology and the site of origin is not exact enough to be able to predict which ventricle is causing the arrhythmia. It is not possible to distinguish premature ventricular beats from premature atrial beats with aberrancy on the basis of QRS morphology.

Work-up

The QT interval should be measured carefully during periods of sinus rhythm (see section on repolarization abnormalities). In complex ventricular arrhythmias, 24-h Holter monitoring may be worthwhile. An echocardiogram may be performed to determine ventricular function or structural abnormalities. Occasionally maternal drugs that cause ventricular arrhythmias may be transferred in utero or post-natally in breast milk.

Ventricular tachycardia. Ventricular tachycardia is a series of three or more repetitive complexes that originate from the ventricles. The complexes are therefore different from the patient's normal ORS; usually, the ORS duration is prolonged for the age of the patient (0.09 s or more in infants). It is therefore usually a 'wide QRS' tachycardia. However, infants may have a QRS duration in VT less than 0.09 s but clearly different from the sinus complex (Table 2). The specific morphology of the ORS is generally not helpful to distinguish VT from supraventricular tachycardia with aberration. However, SVT in infants with a different QRS beyond the first 10-20 beats is rare, therefore, in this situation, a diagnosis of VT should be strongly considered. In infants, the rate of VT may be from 200-500 beats  $. \min^{-1}$ . There may be a slight variation in the R-R interval over several beats. There may be sinus P waves continuing unrelated to VT (AV dissociation), retrograde P waves or no visible P waves. There may also be fusion and capture beats. The diagnosis of VT should be strongly considered if the patient has premature ventricular beats during times of sinus rhythm with a similar morphology to the tachyarrhythmia.

Work-up An underlying cardiac or central nervous system abnormality may be found in infants with VT. The QT interval should be carefully measured (see section on repolarization abnormalities), 24-h Holter monitoring and echocardiogram should be obtained. Treatment is gener-

Accelerated ventricular rhythm. Accelerated ventricular rhythm is also known as 'slow VT' — generally the rate is <200 beats .  $min^{-1}$ . It occurs at approximately the same rate as the infant's sinus rate, and the rhythms tend to alternate.

Work-up

ally indicated.

While these infants most often have a normal heart, a work-up similar to VT is indicated.

# Conclusion

The main objective of the present document was to provide cardiologists, who work with adults, with a practical approach to neonatal electrocardiography, and paediatricians and neonatologists with a tool that should facilitate medical interaction on cardiologic issues. There are important differences between neonatal and adult ECGs. When a cardiologist examines the ECG of an apparently normal and healthy infant the focus has to be on distinguishing between patterns that should cause no alarm and those that require action or additional investigations. To provide clues for this distinction is what the members of the Task Force have attempted to do and, whenever possible or appropriate, steps in management have also been suggested. This document is not intended to be all-inclusive or to substitute for textbooks on paediatric and neonatal ECG.

The manuscript has been reviewed by the Members of the CPGPC: Werner Klein (Chair), Maria Angeles Alonso, Gianfranco Mazzotta, Carina Blomström Lundqvist. The authors are grateful to Pinuccia De Tomasi, BS, for expert editorial support in the preparation of the manuscript.

#### References

- Schwartz PJ, Stramba-Badiale M, Segantini A *et al.* Prolongation of the QT interval and the sudden infant death syndrome. N Engl J Med 1998; 338: 1709–14.
- [2] Schwartz PJ, Priori SG, Bloise R *et al.* Molecular diagnosis in a child with sudden infant death syndrome. Lancet 2001; 358: 1342–3.
- [3] Davignon A, Rautaharju P, Boisselle E, Soumis F, Megelas M, Choquette A. Normal ECG standards for infants and children. Pediatr Cardiol 1979; 1: 123–52.
- [4] Rijnbeek PR, Witsenburg M, Schrama E, Hess J, Kors JA. New normal limits for the paediatric electrocardiogram. Eur Heart J 2001; 22: 702–11.
- [5] Garson A Jr. Electrocardiography. In: Garson A Jr, Bricker JT, Fisher DJ, Neish SR, eds. The Science and Practice of Paediatric Cardiology, 2nd edn. Baltimore, MD: Williams & Wilkins, 1998: 713–88.
- [6] Tippel M. Interpretation of electrocardiograms in infants and children. Images Paediatr Cardiol 1999; 1: 3–13 available at: http://www.health.gov.mt/impaedcard/issue/issue1/ecg1/ ect1.htm#top
- [7] Garson A Jr. Clinically significant differences between the 'old' analog and the 'new' digital electrocardiograms. Am Heart J 1987; 114 (1 Pt 1): 194–7.
- [8] Rijnbeek PR, Kors JA, Witsenburg M. Minimum bandwidth requirements for recording of paediatric electrocardiograms. Circulation 2001; 104: 3087–90.
- [9] Yamamoto H, Miyahara H, Domae A. Is a higher sampling rate desirable in the computer processing of the paediatric electrocardiogram? J Electrocardiol 1987; 20: 321–8.
- [10] Macfarlane PW, Coleman EN, Pomphrey EO, McLaughlin S, Houston A, Aitchison T. Normal limits of the high-fidelity paediatric ECG. Preliminary observations. J Electrocardiol 1989; 22 (Suppl): 162–8.
- [11] Bailey JJ, Berson AS, Garson A Jr *et al.* Recommendations for standardization and specifications in automated electrocardiography: bandwidth and digital signal processing. A report for health professionals by an ad hoc writing group of the Committee on Electrocardiography and Cardiac Electrophysiology of the Council on Clinical Cardiology, American Heart Association. Circulation 1990; 81: 730–9.

- [12] Stramba-Badiale M, Lazzarotti M, Schwartz PJ. Development of cardiac innervation, ventricular fibrillation, and sudden infant death syndrome. Am J Physiol 1992; 263: H1514–22.
- [13] Thomaidis C, Varlamis G, Karamperis S. Comparative study of the electrocardiograms of healthy fullterm and premature newborns. Acta Paediatr Scand 1988; 77: 653–7.
- [14] Stramba-Badiale M, Spagnolo D, Bosi G, Schwartz PJ. Are gender differences in QTc present at birth? MISNES Investigators. Multicenter Italian Study on Neonatal Electrocardiography and Sudden Infant Death Syndrome. Am J Cardiol 1995; 75: 1277–8.
- [15] Schwartz PJ, Montemerlo M, Facchini M et al. The QT interval throughout the first 6 months of life: a prospective study. Circulation 1982; 66: 496–501.
- [16] Vincent GM. Heart rate of Romano–Ward syndrome patients. Am Heart J 1986; 112: 61–4.
- [17] Hofbeck M, Ulmer H, Beinder E, Sieber E, Singer H. Prenatal findings in patients with prolonged QT interval in the neonatal period. Heart 1997; 77: 198–204.
- [18] Ho SY, Fagg N, Anderson RH, Cook A, Allan L. Disposition of the atrioventricular conduction tissues in the heart with isomerism of the atrial appendages: its relation to congenital complete heart block. J Am Coll Cardiol 1992; 20: 904–10.
- [19] Brucato A, Frassi M, Franceschini F et al. Risk of congenital complete heart block in newborns of mothers with anti-Ro/ SSA antibodies detected by counterimmunoelectrophoresis: a prospective study of 100 women. Arthritis Rheum 2001; 44: 1832–5.
- [20] Buyon JP, Hiebert R, Copel J et al. Autoimmune-associated congenital heart block: long-term outcome of children and immunogenetic study. J Am Coll Cardiol 1998; 31: 1658–66.
- [21] Geggel RL, Tucker L, Szer I. Postnatal progression from second to third degree heart block in neonatal lupus syndrome. J Pediatr 1988; 113: 1049–52.
- [22] Trippel DL, Parsons MK, Gillette PC. Infants with long-QT syndrome and 2:1 atrio-ventricular block. Am Heart J 1995; 130: 1130–4.
- [23] Gorgels APM, Al Fadley F, Zaman L, Kantoch MJ, Al Halees Z. The long QT syndrome with impaired atrioventricular conduction: a malignant variant in infants. J Cardiovasc Electrophysiol 1998; 9: 1225–32.
- [24] Van Hare GF, Franz MR, Roge C, Scheinman MM. Persistent functional atrio-ventricular block in two patients with prolonged QT intervals: elucidation of the mechanism of block. PACE 1990; 13: 608–18.
- [25] Lupoglazoff JM, Cheav T, Baroudi G et al. Homozygous SCN5A mutation in long QT syndrome with functional two-to-one atrioventricular block. Circ Res 2001; 89: e16–e21.
- [26] Villain E, Kachaner J, Le Bidois J et al. Bloc auricoloventriculaire partiel et allongement de QT chez quatre prématurés recevant du diphémanil. Arch Fr Pediatr 1990; 47: 33–5.
- [27] Southall DP, Johnson AM, Shinebourne EA, Johnston PG, Vulliamy DG. Frequency and outcome of disorders of cardiac rhythm and conduction in a population of newborn infants. Paediatrics 1981; 68: 58–66.
- [28] Gnota JF, Samson RA. Left bundle branch block in infants with dilated cardiomyopathy conveys a poor prognosis. Cardiol Young 1999; 9: 55–7.
- [29] Stephan E, de Meeus A, Bouvagnet P. Hereditary bundle branch defect: right bundle branch blocks of different causes have different morphologic characteristics. Am Heart J 1997; 133: 249–56.
- [30] Brink PA, Ferreira A, Moolman JC, Weymar HW, van der Merwe PL, Corfield VA. Gene for progressive familial heart block type I maps to chromosome 19q13. Circulation 1995; 91: 1633–40.
- [31] Ewing LL. Intraventricular conduction disturbances in children. Prog Pediatr Cardiol 1994; 4: 11–19.
- [32] Perry JC, Giuffre RM, Garson A. Clues to the electrocardiographic diagnosis of subtle Wolff–Parkinson–White syndrome. J Pediatr 1990; 117: 871–5.

- [33] Sorbo MD, Buja GF, Miorelli M et al. The prevalence of the Wolff–Parkinson–White syndrome in a population of 116 542 young males. G Ital Cardiol 1995; 25: 681–7.
- [34] Munger TM, Packer DL, Hammill SC *et al.* A population study of the natural history of Wolff–Parkinson–White syndrome in Olomsted County, Minnesota, 1953–1989. Circulation 1993; 87: 866–73.
- [35] Paul T, Guccione P, Garson A Jr. Relation of syncope in young patients with Wolff–Parkinson–White syndrome to rapid ventricular response during atrial fibrillation. Am J Cardiol 1990; 65: 318–21.
- [36] Deal BJ, Keane JF, Gillette PC, Garson A. Wolff–Parkinson– White syndrome and supraventricular tachycardia during infancy: management and follow-up. J Am Coll Cardiol 1985; 5: 130–5.
- [37] Perry JC, Garson A. Supraventricular tachycardia due to Wolff–Parkinson–White syndrome in children: early disappearance and late recurrence. J Am Coll Cardiol 1990; 16: 1215–20.
- [38] Saul JP, Walsh EP, Triedman JK. Mechanisms and therapy of complex arrhythmias in paediatric patients. J Cardiovasc Electrophysiol 1995; 6: 1129–48.
- [39] Villain E, Bonnet D, Acar P, Aggoun Y, Sidi D, Kachaner J. Recommendations for the treatment of recurrent supraventricular tachycardia in infants. Arch Pediatr 1998; 5: 133–8.
- [40] Stramba-Badiale M, Nador F, Porta N et al. QT interval prolongation and risk of life-threatening arrhythmias during toxoplasmosis prophylaxis with spiramycin in neonates. Am Heart J 1997; 133: 108–11.
- [41] Cimaz R, Stramba-Badiale M, Brucato A, Catelli L, Panzeri P, Meroni PL. QT interval prolongation in asymptomatic anti-SSA/Ro-positive infants without congenital heart block. Arthritis Rheum 2000; 43: 1049–53.
- [42] Schwartz PJ, Priori SG, Napolitano C. The long QT syndrome. In: Zipes DP, Jalife J, eds. Cardiac electrophysiology: from cell to bedside, 3rd edn. Philadelphia: WB Saunders, 2000: 597–615.
- [43] Priori SG, Napolitano C, Schwartz PJ. Low penetrance in the long QT syndrome. Clinical impact. Circulation 1999; 99: 529–33.
- [44] Schwartz PJ, Priori SG, Dumaine R et al. A molecular link between the sudden infant death syndrome and the long-QT syndrome. N Engl J Med 2000; 343: 262–7.
- [45] Ackerman MJ, Siu BL, Sturner WQ *et al.* Postmortem molecular analysis of SCN5A defects in sudden infant death syndrome. JAMA 2001; 286: 2264–9.
- [46] Schwartz PJ, Priori SG, Spazzolini C et al. Genotypephenotype correlation in the long-QT syndrome: gene-specific triggers for life threatening arrhythmias. Circulation 2001; 103: 89–95.
- [47] Garson A Jr, Dick M 2nd, Fournier A *et al*. The long QT syndrome in children. An international study of 287 patients. Circulation 1993; 87: 1866–72.
- [48] Malfatto G, Beria G, Sala S, Bonazzi O, Schwartz PJ. Quantitative analysis of T wave abnormalities and their prognostic implications in the idiopathic long QT syndrome. J Am Coll Cardiol 1994; 23: 296–301.
- [49] Villain E, Levy M, Kachaner J, Garson A Jr. Prolonged QT interval in neonates: benign, transient, or prolonged risk of sudden death. Am Heart J 1992; 124: 194–7.
- [50] Brugada J, Brugada R, Brugada P. Right bundle branch block and ST-segment elevation in leads V1 through V3: a marker for sudden death in patients without demonstrable structural heart disease. Circulation 1998; 97: 457–60.
- [51] Priori SG, Napolitano C, Giordano U, Collisani G, Memmi M. Brugada syndrome and sudden cardiac death in children. Lancet 2000; 355: 808–9.
- [52] Suzuki H, Torigoe K, Numata O, Yazaki S. Infant case with a malignant form of Brugada Syndrome. J Cardiovasc Electrophysiol 2000; 11: 1277–80.